

Peri-operative ovarian cancer guidelines: major intra-operative and post-operative bleeding and thromboembolic events

Christina Fotopoulou 🕒 ,¹ Dimitrios Haidopoulos,² Ralf Ulrich Trappe³



Christina Fotopoulou

¹Department of Gynaecologic Oncology, Imperial College London Faculty of Medicine, London, UK

Biography: Christina Fotopoulou is the Professor of Gynaecological Cancer Surgery in the Department of Surgery and Cancer, Faculty of Medicine of Imperial College London, UK. She is the Deputy director of the Ovarian Cancer Action Research Centre at Imperial College. She holds an honorary chair in the Gynaecology Department at the Charite' University of Berlin, where she was trained and then later took the role of the Vice Director of the Gynecological Department. Her surgical and scientific expertise focuses on the management of patients with advanced and relapsed ovarian cancer, profiling of tumor heterogeneity and integration of tumor biology factors with surgical effort under the umbrella of individualization of surgical care. She has served as the Chair of the guidelines committees of the British Gynaecological Cancer Society (BGCS) and of ESGO (European Society of Gynaecologic Oncology). She has been an elected member of the ESGO Council and is also a member of the German AGO- Ovarian Cancer Group. She is on the editorial board and reviewer of numerous international gynaecological and oncological journals and is a member of various international oncological committees, including BGCS, ASCO, ESGO, IGCS, ESMO, ENGOT, AGO, SGO and NOGGO.

For numbered affiliations see end of article.

Correspondence to

Professor Christina Fotopoulou, Department of Gynaecologic Oncology, Imperial College London Faculty of Medicine, London, London, UK; chfotopoulou@gmail.com

For 'Presented at statement' see end of article.

Accepted 18 August 2022 Published Online First 3 October 2022



© IGCS and ESGO 2022. No commercial re-use. See rights and permissions. Published by BMJ.

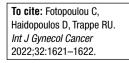

Intra-operative and post-operative bleeding is not common in advanced ovarian cancer surgery. Nevertheless, a multidisciplinary major hemorrhage protocol should be adopted by any center performing cytoreductive procedures. Surgical, pharmacological, and interventional radiology options should be part of the armamentarium, depending on each individual situation, timing, and available resources (Figure 1).

Surgical options include standardized maneuvers for prophylaxis and bleeding control, local hemostatic agents, and ligation of relevant feeding vessels.¹ Packing of the abdomen is seen as 'ultima ratio' in cases of

Ма	nagement in high risk patients with previous VTE	ESG European Society of Gynaecological Oncolo
•	requiring bridging of VKAs with heparin/LMWH at therapeutic doses [IV, B].	
•		
•	are no longer on anticoagulation and patients with non-severe thrombophilia without previous VTE should receive preoperative (evening before surgery) and prolonged postoperative thromboprophylaxis for 28 days with LMWH at prophylactic does similar to routine patients without thrombophilia or previous thrombosis [V, C].	
	anticoaguiation and should be managed with bridging as per instructions above [v, b].	

Figure 1 The risk profile of patients with ovarian cancer who undergo radical cytoreductive procedures has evolved over time, bringing more challenges to the peri-operative care of such patients. A thorough understanding of aspects around thrombophilia and thrombogenesis is crucial to minimize surgical morbidity. LMWH, low molecular weight heparin; VKA, vitamin-K antagonists; VTE, venous thromboembolism.



Video 1 The risk profile of patients with ovarian cancer who undergo radical cytoreductive procedures has evolved over time bringing more challenges to the peri-operative care of such patients. A thorough understanding of aspects around thrombophilia and thrombogenesis is crucial to minimize surgical morbidity.

uncontrollable bleeding and hemodynamic instability.^{2 3} Close interdisciplinary collaboration between anesthetists, interventional radiologists, surgeons, and hematologists⁴ is key for the successful management without excessive increase of morbidity and mortality.⁵

The same applies also for the prophylaxis and management of peri-operative thromboembolic events: restrictive use of inferior vena cava filters, prolonged post-operative prophylactic anticoagulation, increased use of NOAKs, postponing elective/non-emergency procedures after a fresh thromboembolic event, are some of the key principles of thromboembolic management.

Author affiliations

¹Department of Gynaecologic Oncology, Imperial College London Faculty of Medicine, London, UK

²Division of Gynecologic Oncology, 1st Department of Obstetrics and Gynecology, Alexandra Hospital, National and Kapodistrian University of Athens, Athens, Greece ³Department of Hematology and Oncology, Christian-Albrechts-Universität zu Kiel, Kiel, Schleswig-Holstein, Germany

Presented at

Published in partnership with the European Society for Gynecologic Oncology and BMJ

 $\ensuremath{\textbf{Contributors}}$ All authors collected data, wrote the statements and made the videos.

Funding The authors have not declared a specific grant for this research from any funding agency in the public, commercial or not-for-profit sectors.

Competing interests None declared.

Patient consent for publication Not applicable.

Ethics approval Not applicable.

Provenance and peer review Commissioned; internally peer reviewed.

Data availability statement Data are available in a public, open access repository.

ORCID iD

Christina Fotopoulou http://orcid.org/0000-0001-6375-9645

REFERENCES

- 1 Martínez-Calle N, Hidalgo F, Alfonso A, *et al.* Implementation of a management protocol for massive bleeding reduces mortality in non-trauma patients: results from a single centre audit. *Med Intensiva* 2016;40:550–9.
- 2 Achneck HE, Sileshi B, Jamiolkowski RM, et al. A comprehensive review of topical hemostatic agents: efficacy and recommendations for use. Ann Surg 2010;251:217–28.
- 3 Kumar S, Sharma JB, Karmakar D, *et al.* Combined intraabdominal pelvic packing during cytoreductive surgery in advanced epithelial ovarian cancer: a case series. *Arch Gynecol Obstet* 2012;285:1125–32.
- 4 Dobritz M, Engels H-P, Schneider A, et al. Detection of intestinal bleeding with multi-detector row CT in an experimental setup. How many acquisitions are necessary? Eur Radiol 2009;19:2862–9.
- 5 WOMAN Trial Collaborators. Effect of early tranexamic acid administration on mortality, hysterectomy, and other morbidities in women with post-partum haemorrhage (woman): an international, randomised, double-blind, placebo-controlled trial. *Lancet* 2017;389:2105–16.