



Department of Surgical
Oncology, Institut Universitaire
du Cancer Toulouse Oncopole
Département de chirurgie,
Toulouse, France

Correspondence to

Dr Gwenael Ferron,
Institut Universitaire du
Cancer Toulouse Oncopole
Département de chirurgie,
Toulouse 31059, France; ferron.
gwenael@iuct-oncopole.fr

Accepted 25 July 2022
Published Online First
2 August 2022

Psoas hitch ureteral reimplantation in 10 steps in oncologic surgery

Hélène Leray ¹, Martina Aida Angeles, Kelig Vergriete, Anne-Sophie Navarro,
Alejandra Martinez ², Gwenael Ferron ¹

SUMMARY

In gynecological oncologic surgery, partial ureteral resection may be required to achieve a complete resection of the disease.¹ According to the length of ureteral defect, ureteroneocystostomy with psoas hitch can be indicated for ureteral reimplantation, especially when the resection involves the pelvic portion of the ureter. The principle of the psoas hitch technique is to mobilize the bladder, to transpose it to the ipsilateral psoas muscle, and to suture the ureter into the bladder with a tension-free anastomosis. However, when ureteral resection is too large to perform a ureteral reimplantation with psoas hitch technique, Boari bladder flap can be performed.²

The psoas hitch technique was performed on a 75-year-old patient diagnosed with a pelvic recurrence of a uterine sarcoma previously treated by

total hysterectomy, bilateral salpingo-oophorectomy and adjuvant radiotherapy. The management of this recurrence required neoadjuvant chemotherapy with doxorubicin and dacarbazine before the surgical procedure. The surgery comprised the en-bloc removal of the recurrence with a rectosigmoid resection and the resection of the pelvic portion of the left ureter. The patient consented to publication of this case study and the accompanying images.

The video shows our proposed standardized surgical procedure which takes an open approach to create psoas hitch ureteral reimplantation in a step-wise approach (Video 1). The surgery also included a mechanical colorectal anastomosis and an omental flap which are not included in this video.

We divided the procedure into 10 steps:

Step 1: Specimen removal

INTERNATIONAL JOURNAL OF
GYNECOLOGICAL CANCER

PSOAS HITCH URETERAL REIMPLANTATION IN 10 STEPS

Hélène Leray; Martina Aida Angeles; Kelig Vergriete; Anne-Sophie Navarro;
Alejandra Martinez; Gwénaél Ferron



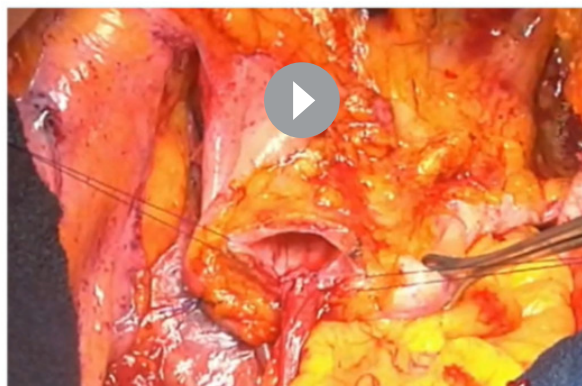

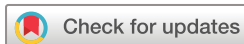

© IGCS and ESGO 2022. No commercial re-use. See rights and permissions. Published by BMJ.

To cite: Leray H, Angeles MA, Vergriete K, et al. *Int J Gynecol Cancer* 2022;**32**:1208–1209.



Copyright © 2020 BMJ Publishing Group Ltd, International Gynecologic Cancer Society, & European Society of Gynaecological Oncology. All rights reserved.

Video 1 Ureteroneocystostomy with psoas hitch to perform a ureterovesical tension-free anastomosis after pelvic ureteral resection.

- Step 2: Ureteral mobilization
- Step 3: Bladder mobilization
- Step 4: Bladder fixation to the psoas muscle (psoas hitch)
- Step 5: Cystotomy
- Step 6: Ureter spatulation
- Step 7: Posterior wall ureterovesical anastomosis
- Step 8: Pig-tail stent insertion
- Step 9: Anterior wall ureterovesical anastomosis
- Step 10: Bladder closure

Ureteroneocystostomy with psoas hitch should be considered for ureteral reimplantation after pelvic ureteral resection for gynecological malignancies,³ particularly those located close to the pelvic brim, as it allows a ureterovesical tension-free anastomosis. Post-operative complications can include urinary leakage, hydronephrosis due to ureteral stricture, urinary tract infection and stent-related dysuria.^{3,4} Previous radiotherapy is associated with a higher incidence of post-operative complications. These can usually be managed with a conservative approach, without surgical reintervention.^{3,4}

Twitter Alejandra Martinez @Alejandra

Contributors HL: Conceptualization, video editing, writing-original draft. MAA: Conceptualization, video editing, supervision, writing-review. KV: Conceptualization, video editing, writing-original draft. A-SN: Conceptualization, video editing, writing-original draft. AM: Conceptualization, project administration, supervision, writing-

review. GF: Guarantor, conceptualization, project administration, surgery and video recording, supervision, writing-review.

Funding The authors have not declared a specific grant for this research from any funding agency in the public, commercial or not-for-profit sectors.

Competing interests None declared.

Patient consent for publication Not applicable.

Ethics approval Not applicable.

Provenance and peer review Commissioned; externally peer reviewed.

Data availability statement There are no data in this work.

ORCID iDs

Hélène Leray <http://orcid.org/0000-0001-9965-2428>

Alejandra Martinez <http://orcid.org/0000-0002-7633-3536>

Gwenael Ferron <http://orcid.org/0000-0002-8545-4700>

REFERENCES

- 1 Costantini B, Vizzielli G, Fanfani F, *et al.* Urologic surgery in gynecologic oncology: a large single-institution experience. *Eur J Surg Oncol* 2014;40:756–61.
- 2 Andrade C, Narducci F, Bresson L, *et al.* Boari flap ureteroneocystostomy in an oncological patient. *Gynecol Oncol* 2016;143:193.
- 3 Federico A, Gallotta V, Foschi N, *et al.* Surgical outcomes of segmental ureteral resection with ureteroneocystostomy after major gynecologic surgery. *Eur J Surg Oncol* 2020;46:1366–72.
- 4 van den Heijkant F, Vermeer TA, Vrijhof EJE, *et al.* Psoas Hitch ureteral reimplantation after surgery for locally advanced and locally recurrent colorectal cancer: complications and oncological outcome. *Eur J Surg Oncol* 2017;43:1869–75.