

2022-RA-1131-ESGO HUMAN PAPILLOMAVIRUS GENOTYPE AND PROGNOSTIC FACTORS OF VAGINAL CANCER

¹Chyong-Huey Lai, ²Hsiu-Jung Tung, ³You-Chen Wang, ³Min-Jie Liao, ⁴Shih-Ming Jung, ⁵Lan-Yan Yang. ¹Obstetrics and Gynecology, Chang Gung Memorial Hospital, Linkou Branch and Chang Gung University, Taoyuan City, Taiwan; ²Department of Obstetrics and Gynecology, Chang Gung Memorial Hospital, Linkou Branch and Chang Gung University, Taoyuan city, Taiwan; ³Department of Obstetrics and Gynecology, Chang Gung Memorial Hospital, Keelung Branch, Keelung city, Taiwan; ⁴Department of Pathology, Chang Gung Memorial Hospital and Chang Gung University College of Medicine, Taoyuan City, Taiwan; ⁵Clinical Trial Center, Chang Gung Memorial Hospital Linkou Branch, Taoyuan City, Taiwan

10.1136/ijgc-2022-ESGO.950

Introduction/Background The natural history of invasive vaginal cancer has been minimally investigated. We aimed to investigate HPV distribution and prognostic factors in vaginal cancer (VC).

Methodology We retrospectively reviewed medical records of patients with VC who received primary treatment between 1989 and 2020. General polymerase chain reaction (PCR) SPF1/GP6+ followed by revert-blot detection was performed for human papillomavirus (HPV) genotyping. E6 type-specific PCR of the top-5 prevalent types was performed to reconfirm HPV-negative status. P16INK4a immunohistochemistry staining was performed. Univariate and multivariate analyses were performed to identify predictors of clinical outcomes.



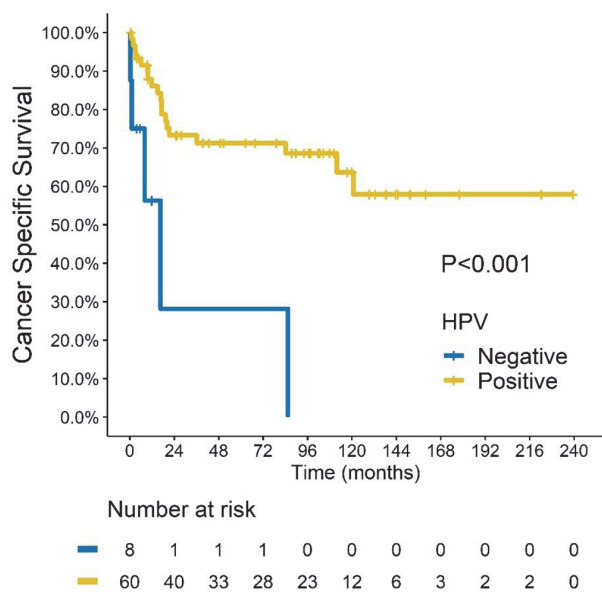

Abstract 2022-RA-1131-ESGO Figure 1

Results A total of 73 vaginal carcinoma patients eligible for analysis. Median follow-up time was 88.6 months (range 0.56–239.5 months). 66 patients (90.4%) were diagnosed as squamous cell carcinoma (SCC) and 7 (9.6%) as non-SCC. HPV DNA sequences were detected in 88.7% of SCC specimens, and 83.3% of non-SCC VC ($P = 0.543$). The leading types were HPV16 (51.7%), HPV52 (13.3%) and HPV58 (11.7%). HPV-positivity was associated with better 5-year cancer-specific survival (CSS) (70.8% vs 35.7%, $P = 0.005$). Because there was strong correlation between p16-positivity and HPV-positivity ($P < 0.001$), they were alternatively entered in multivariate analysis. In both models, pelvic lymph node (PLN) metastasis (HR 4.72, 95%confidence interval [CI] 1.505–14.804, $P =$

0.008 or 6.35, 95%CI 1.871–21.564, $P = 0.003$) was a significant adverse predictor of CSS, while p16 (HR 0.049, 95% CI 0.01–0.229, $P < 0.001$) or HPV-positivity (HR 0.129, 95%CI 0.036–0.466, $P = 0.002$) was related to better prognosis. International Federation of Gynaecology and Obstetrics stage (III/IV vs I/II) was significant in univariate analysis, but was not significant in either model.



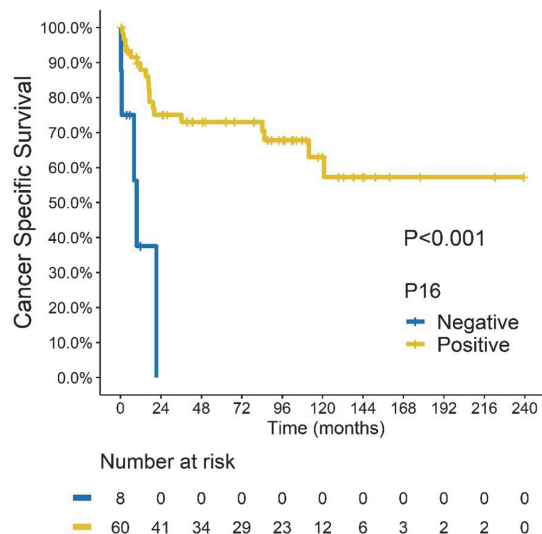

Abstract 2022-RA-1131-ESGO Figure 2

Conclusion PLN metastasis was a significant adverse predictor, while p16-positivity or HPV-positivity (alternatively) was a significant factor of better prognosis.

2022-VA-1138-ESGO LAPAROSCOPIC ANTERIOR RESECTION WITH TOTAL VAGINECTOMY

VN Raju K, Pavan kumar Jonnada, Zeeba Usofi, B Madhu, K Pradeep, Syed Nusrath. BIACHRI, hyd, India

10.1136/ijgc-2022-ESGO.951

Introduction/Background This is a video demonstration of laparoscopic anterior exenteration with total vaginectomy for vaginal squamous cell cancer in a young female.

Methodology Techniques of dissection and surgical demonstration of anterior exenteration with total vaginectomy

Results Video demonstrated in the given format

Conclusion laparoscopic anterior exenteration with total vaginectomy is an acceptable surgical procedure with minimal morbidity for the management of locally advanced vaginal cancer.

2022-VA-1152-ESGO SIGMOID NEOVAGINA AND DOUBLE V-Y FLAP RECONSTRUCTION AFTER A TOTAL PELVIC INFRALEVATOR EXENTERATION

¹Felix Boria, ²Enrique Chacón, ³Monica Gutierrez, ²Nabil Manzour, ³Teresa Castellanos, ³Daniel Vazquez, ³Luis Chiva. ¹Gynecologic oncology department, Clinica universidad de Navarra, MADRID, Spain; ²Gynecologic oncology, Clinica Universidad de Navarra, Pamplona, Spain; ³Gynecologic oncology, Clinica Universidad de Navarra, Madrid, Spain

10.1136/ijgc-2022-ESGO.952

Introduction/Background Pelvic reconstruction after pelvic exenteration is a challenge for gynecologic oncology surgeons. In this vulvar relapse case, a huge defect was left in the perineum after the exenteration. We decided to do a double V-YT flap in order to fill all the defect and a sigmoid neovagina for the sexual reconstruction and to avoid an empty pelvis syndrome.

Methodology Video edited.

Results .

Conclusion .

2022-RA-1155-ESGO

FEASIBILITY OF HAND ASSISTED LAPAROSCOPIC SENTINEL NODE BIOPSY IN VULVAR CANCER USING COMBINED RADIOACTIVE AND FLUORESCENCE GUIDANCE

Giuseppina Fais, Alfonso Altieri, Giulia Carboni, Giuseppe Deo, Maria Luisa Fais, Andrea Ungredda, Valerio Mais, Stefano Angioni, Michele Peiretti. *Department of Surgical Sciences, Division of Gynecology and Obstetrics, University of Cagliari, Italy*

10.1136/ijgc-2022-ESGO.953

Introduction/Background The aim of this preliminary retrospective study was to assess the feasibility and accuracy of Indocyanine Green (ICG) sentinel lymph node (SLN) sampling using a laparoscopic camera during vulvar cancer staging.

Methodology Retrospective study. Between 2016 and 2022, 9 women with diagnosis of vulvar cancer underwent radical vulvectomy and inguinofemoral lymphadenectomy; in 2 (22%) selected cases we performed ICG SLN mapping using the IMAGE1 laparoscopic camera combining with Tc99(m)-nanocolloid during open surgery.



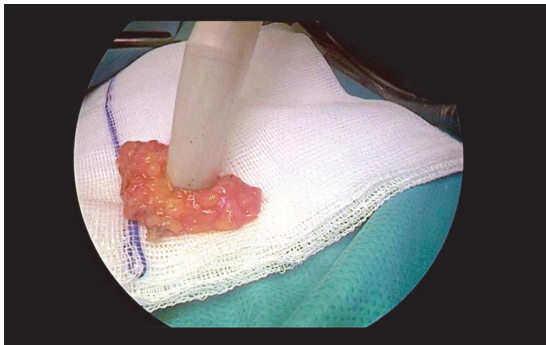

Abstract 2022-RA-1155-ESGO Figure 1



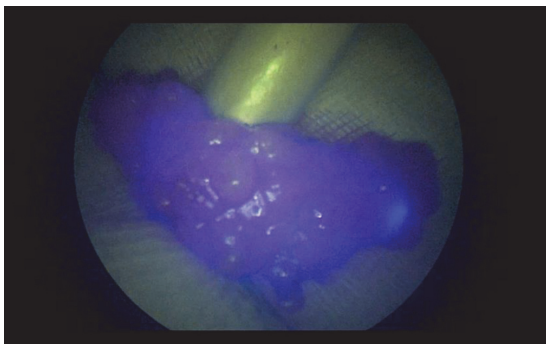

Abstract 2022-RA-1155-ESGO Figure 2

Results The median age of patients was 73 (range 84–60) years. Mean operative time 212.5 minutes. The overall detection rate of SLN mapping was 100%. No post-operative short or long-term SLN complications related to the procedure were observed.

Conclusion Real-time NIR technology supported by the IMAGE1 S by Storz is a reliable system and represents a consolidated method for SLN mapping in selected cases with vulvar cancer.

In our study we confirmed the feasibility of Hand-Assisted Laparoscopy during an open procedure to detect groin SLN with ICG in vulvar cancer. This approach can be used in combination with Tc99(m)-nanocolloid, increasing the detection rate or it can be an appropriate option to detect SLN in those countries where Tc99(m)-nanocolloid is not available or cannot be practiced.

The use of laparoscopic camera for ICG SLN mapping seems to be accessible and inexpensive. Further studies are needed to evaluate the accuracy and oncological outcomes.

2022-RA-1162-ESGO

PROACTIVE MANAGEMENT IN VULVAR RADIOTHERAPY FACILITATES TREATMENT COMPLETION

¹Inbal Golomb, ²Eliya Shachar, ¹Dorin Berman, ¹Adi Davidovitch, ¹Yasmin Korzetz, ¹Yasmin Natan Oz, ¹Tatiana Rabin. ¹Radiation Oncology, Tel Aviv Medical Center, Tel Aviv, Israel; ²Medical Oncology, Tel Aviv Medical Center, Tel Aviv, Israel

10.1136/ijgc-2022-ESGO.954

Introduction/Background Vulvar carcinoma is a rare malignancy, accounting for 4% of gynecological malignancies. Radiotherapy is commonly used and highly effective yet associated with severe adverse effects and psychological implications which limit treatment completion. Only 50% of patients complete the radiotherapy planned treatment (>20 fractions, duration <8 weeks and <1 week of break). Guidelines for management and supportive care during radiotherapy for vulvar carcinoma are lacking.

Methodology We retrospectively analyzed medical charts of patients who underwent radiotherapy for vulvar carcinoma from October 2018-December 2021.

Results Among 17 patients treated at our institution, 8 received definitive therapy, 8 adjuvant treatment, and 1 palliative radiation. Radiation doses ranged from 36–66Gy. Seven patients were treated with an electron boost, 2 with a brachytherapy boost. The most common side effects included local pain, requiring analgesics and cannabis among 12 women and skin burns in 15 women, 5 had grade III burns, of which one required hyperbaric oxygenation.

In an effort to facilitate treatment completion, a proactive approach was employed, including instruction and guidance regarding the treatment process prior to initiation. Close monitoring entailing weekly physician visits, and with the onset of adverse events, more intense 2–3 assessments per week were instituted, focusing on pain alleviation. In an effort to ease the emotional burden and anxiety, patients were supported by a social worker and psychologist. Treatment breaks were initiated by physician prior to severe burn development in order to prevent longer breaks or cessation of radiotherapy. Eleven patients had physician-initiated breaks, with an average duration of 4.3 days. Four women had breaks over 1 week (median 9.5 days), all in the definitive treatment setting. All patients completed the treatment regimen. With an average